

Use of enoxaparin in the setting of warfarin induced calciphylaxis in an ESRD patient with a mechanical heart valve

Nisha Patel¹, Peter Gregos¹, Soniya Chandrasekhara¹, and Eshan Patel¹

¹NewYork-Presbyterian Brooklyn Methodist Hospital

August 10, 2020

Abstract

Calciphylaxis creates a challenge in anticoagulation therapy for patients with mechanical heart valves and ESRD as warfarin cannot be used. We describe our approach in using enoxaparin as an alternative for anticoagulation in a patient with a mechanical heart valve and ESRD who developed calciphylaxis from warfarin.

Hosted file

Case report- Calciphylaxis and Enoxaparin Final.pdf available at <https://authorea.com/users/350010/articles/474964-use-of-enoxaparin-in-the-setting-of-warfarin-induced-calciphylaxis-in-an-esrd-patient-with-a-mechanical-heart-valve>



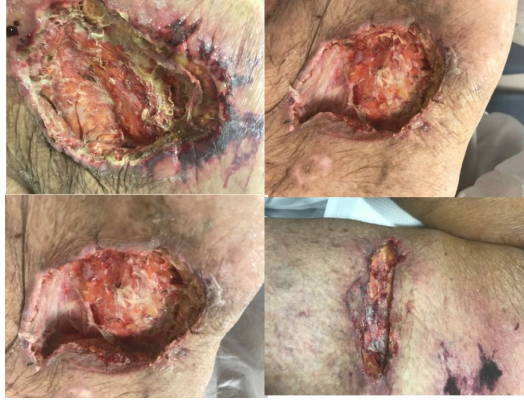

Figure 1. Bilateral lower extremity necrotic ulcers after debridement

